



Image of the month

Bouveret syndrome management

Tratamiento del síndrome de Bouveret



Maria Pilar Guillén-Paredes,* Josefa Martínez-Fernández, Diego Flores-Funes, Miguel Ángel Jiménez-Ballester

Servicio de Cirugía General y Digestiva, Hospital Comarcal del Noroeste, Caravaca de la Cruz, Murcia, Spain



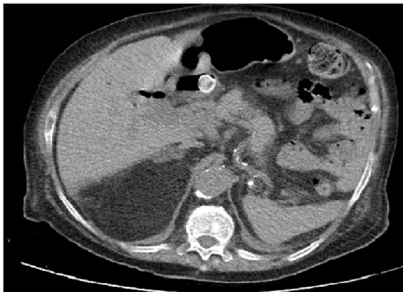

Fig. 1

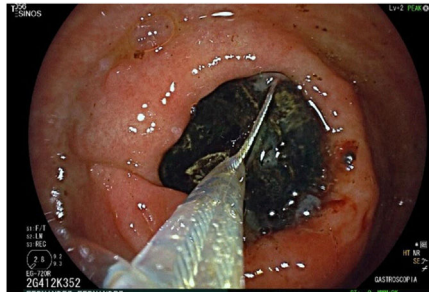

Fig. 2

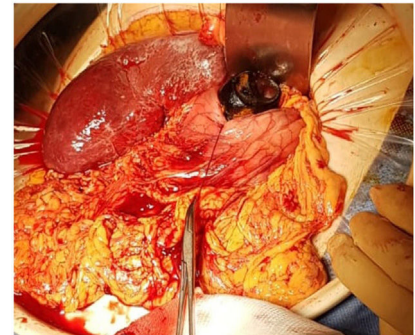

Fig. 3

A 78-year-old patient with a history of hypertension, osteoporosis, nephrectomy, and prosthesis attending the emergency department with vomiting and abdominal pain. Thoracoabdominal CT scan (Fig. 1) and gastroscopy (Fig. 2) showed an endoluminal image at the level of the second portion of the duodenum corresponding to an occlusive gallstone migration (Bouveret syndrome). As it was impossible to remove it, emergency surgery was indicated (Fig. 3).

* Corresponding author.

E-mail address: magirapi@hotmail.com (M.P. Guillén-Paredes).

<http://dx.doi.org/10.1016/j.cireng.2022.08.003>

2173-5077/© 2022 AEC. Published by Elsevier España, S.L.U. All rights reserved.