

NEUROLOGÍA

NEUROLOGÍA

SACCOSA

SACCOSA

Valences 8

Valences 93

Talle Maria Maria Maria Maria

Talle Maria Maria Maria Maria Maria Maria

Talle Maria Maria Maria Maria Maria Maria Maria

Talle Maria Mar

www.elsevier.es/neurologia

LETTER TO THE EDITOR

Generalized edema with pregabalin in a patient with fibromyalgia



Edema generalizado por pregabalina en una paciente con fibromialgia

Dear Editor:

Fibromyalgia (FM) is a chronic condition defined by widespread body pain, tenderness to palpation of tender point areas, and constitutional symptoms. The diagnosis of FM is based on the classification criteria of the American College of Rheumatology, it is usually made between the ages of 20 and 50 years and is more prevalent in women. Migraine has been diagnosed in 63% of FM patients presenting with headache, hence, potential links between FM and headache have been described. 1,2 Pregabalin is an antiepileptic drug used in the management of chronic pain conditions such as FM. A Cochrane analysis of randomized controlled trials showed that doses ranging from 300 to 600 mg of pregabalin were associated with a reduction in pain intensity over 12-26 weeks when compared with a placebo in FM patients with moderate or severe pain. Tolerable adverse events such as dizziness, somnolence, weight gain, and peripheral edema were observed in a small proportion of patients.3

A 50-year-old woman with a 15-year history of migraine without aura and widespread body pain was diagnosed with FM in 2005, she began treatment with pregabalin 75 mg twice a day and zolmitriptan 2.5 mg as needed for headache. The patient attended our outpatient clinic for several years and remained in reasonable pain control with 150 mg pre-

gabalin daily. In 2013 she had an FM crisis that was treated with tramadol and desvenlafaxine for a three-month period after which she continued with the original 150 pregabalin daily dose. In 2016 a crisis of FM, arterial hypertension, and insomnia was precipitated by her divorce. At that time pregabalin was increased to 75 mg three times daily and Valsartan/Hydrochlorothiazide 80 mg/12.5 mg/day was initiated. In October 2020, due to relapses of FM, she decided to obtain a second opinion with a rheumatologist who increased her pregabalin dose to 150 mg three times a day. One month later, the patient returned to our clinic due to a 15 kg weight gain, severe generalized pitting edema (3+), and symptomatic hypotension (Fig. 1). We assessed renal, hepatic, and cardiac function laboratories as well as performed a thoracoabdominal CT, a transthoracic echocardiogram, chest X-ray, and arterial and vein ultrasounds of the four limbs. All these studies were within normal ranges. Pregabalin was discontinued and after 6 weeks, the patient returned to her baseline weight and the generalized edema disappeared (Fig. 2).

Pregabalin's mechanism of action is binding to the $\alpha2\delta$ subunit of presynaptic voltage-gated calcium channels in presynaptic neurons, thereby reducing the release of the excitatory neurotransmitter glutamate.⁴ Peripheral edema and worsening of heart failure symptoms have been reported with the use of pregabalin for neuropathic pain.^{4,5} These effects may be the result of the antagonism of L-type calcium channels in the vasculature causing vasodilation, similar to the mechanism of calcium channel blockers used to treat hypertension.⁴ L-type calcium channels are widely distributed in the smooth muscle cells of peripheral arteries, their blockage dilates the systemic vasculature, substantially reducing blood pressure and may cause edema. In this

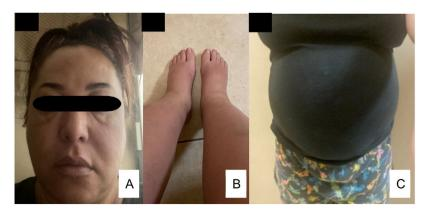

Figure 1 Facial edema (A), lower limbs edema (B), thorax and abdomen edema (C).

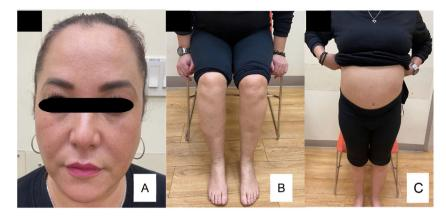

Figure 2 Six weeks after discontinued pregabalin facial edema (A), lower limbs edema (B), and thorax and abdomen edema (C) disappeared.

patient, generalized edema was observed when the daily dose of pregabalin was increased from 150 mg to 450 mg. The recommended daily dose of this drug for the treatment of FM ranges from 300 to 600 mg.³ The peripheral edema as an adverse event increases with the patient's age and is dosagedependent. It has been observed in 15% of older patients and in 7.6% of those younger than 64 years. The peripheral edema increases from 3.7% in pregabalin doses <150 mg/day to 11.5% in doses ranging from 300 to 600 mg/day. 6 In our patient, the generalized edema and the arterial hypotension were results of the dosage increment of pregabalin and the subsequent vasodilation due to the drug's antagonism of the L-type calcium channel in the vasculature. Ethnic pharmacokinetics and pharmacodynamic differences between populations may be the origin of the susceptibility to develop this dose-dependent generalized edema in our patient. To our knowledge, pregabalin-induced severe generalized edema has not been reported in the literature and is prone to be unrecognized as an adverse effect of this drug.

Funding

This research did not receive any specific grant from funding agencies in the public, commercial, or not-for-profit sectors.

Conflict of interest

All authors declare no compelling conflicts of interest.

References

1. Marcus DA, Bernstein C, Rudy TE. Fibromyalgia and headache: an epidemiological study supporting migraine as part of the fibromyalgia syndrome. Clin Rheumatol. 2005;24:595—601, http://dx.doi.org/10.1007/s10067-005-1121-x.

- Wolfe F, Smythe HA, Yunus MB, Bennet RM, Bombardier C, et al. The American College of Rheumatology 1990 criteria for the classification of fibromyalgia. Report of the Multicenter Criteria Committee. Arthritis Rheum. 1990;33:160-72, http://dx.doi.org/10.1002/art.1780330203.
- 3. Derry S, Cording M, Wiffen PJ, Law S, Phillips T, Moore RA. Pregabalin for pain in fibromyalgia in adults. Cochr Datab Syst Rev. 2016, http://dx.doi.org/10.1002/14651858.CD011790.pub2. Art. No.: CD011790.
- 4. Gallagher R, Apostle N. Peripheral edema with pregabalin. CMAJ. 2013;185, http://dx.doi.org/10.1503/cmaj.121232.
- Page RLII, Cantu M, Lindenfeld J, Hergott LJ, Lowes BD. Possible heart failure exacerbation associated with pregabalin: case discussion and literature review. J Cardiovasc Med. 2008;9:922-5, http://dx.doi.org/10.2459/JCM.0b013e3282fb7629.
- Freynhagen R, Serpell M, Emir B, Whalen E, Parsons B, et al. A comprehensive drug safety evaluation of pregabalin in peripheral neuropathic pain. Pain Pract. 2015;15:45–57.

H.R. Martínez^{a,b,*}, J.A. Figueroa-Sanchez^{a,b}, I. Rodriguez-Gonzalez^{a,b}, G.P. Rodriguez-Gomez^a

 ^a Tecnologico de Monterrey, Escuela de Medicina y Ciencias de la Salud, Monterrey N.L., Mexico
 ^b Institute of Neurology and Neurosurgery, Zambrano-Hellion Hospital, San Pedro Garza García, Mexico

* Corresponding author.

E-mail addresses: hr.martinez.neuro@gmail.com, hector.ramon@tec.mx (H.R. Martínez).

https://doi.org/10.1016/j.nrl.2022.04.004 0213-4853/

© 2022 Sociedad Española de Neurología. Published by Elsevier España, S.L.U. This is an open access article under the CC BY-NC-ND license (http://creativecommons.org/licenses/by-nc-nd/4.0/).