



ORIGINAL ARTICLE

Orexin A associates with inflammation by interacting with OX1R/OX2R receptor and activating prepro-Orexin in cancer tissues of gastric cancer patients



Shengjuan Hu^{a,*,1}, Jianguo Niu^{b,1}, Rong Zhang^c, Ximei Li^a, Ming Luo^a, Tian Sang^a, Jianyang Guo^a, Jun Liu^a, Xiaoling Ding^a, Xuemei Li^a, Yuhong Ma^a, Ruiping Gao^a

^a Digestive division, Endoscopic center, People's Hospital of Ningxia Hui Autonomous Region, Yinchuan, China

^b Ningxia Key Laboratory of Cerebrocranial Diseases, Ningxia Medical University, Yinchuan, China

^c 521 Hospital of Norinco Group, Xi'an, China

Received 21 August 2019; accepted 25 October 2019

KEYWORDS

Orexin A;
OX1R;
Prepro-Orexin;
Gastric cancer

Abstract

Objective: Gastric cancer (GC) has become the second leading cause for cancer-associated death. This study aimed to investigate Orexin A levels and associated receptors in tumor tissues of GC patients.

Patients and methods: Forty-six consecutive gastric cancer patients (GC, $n = 46$) and 13 chronic atrophic gastritis patients (CAG, $n = 13$) were recruited. Meanwhile, 18 health individuals visiting Medical Examination Department were involved as control (N group, $n = 18$). ELISA was used to examine Orexin A concentration. Immunohistochemistry assay was used to examine OX1R and OX2R. HE staining was applied to evaluate inflammation. qRT-PCR was employed to detect OX1R, OX2R, prepro-Orexin mRNAs. Serum *Helicobacter pylori* (*H. pylori*) infection was measured.

Results: Orexin A expression in GC patients was significantly up-regulated compared to N group and CAG group ($p < 0.05$). Orexin A expression was increased in CAG group compared to N group ($p < 0.05$). Gastric cancer tissues exhibited significantly obvious inflammation compared to N group and CAG group ($p < 0.05$). OX1R and OX2R expressions were significantly down-regulated in GC group compared to N group and CAG group ($p < 0.05$). OX1R and OX2R were lower significantly in GC group compared to CAG group ($p < 0.05$). Prepro-Orexin was significantly depleted in tumor tissues of GC group compared to N group and CAG group ($p < 0.05$). Orexin A expression was un-associated with gender, age and differential grades ($p > 0.05$). CAG and GC patients demonstrated higher *H. pylori* infection rates.

Conclusion: Orexin A was associated with inflammation by interacting with OX1R/OX2R receptor and activating prepro-Orexin in tumor tissues of gastric cancer patients.

© 2019 Published by Elsevier España, S.L.U.

* Corresponding author.

E-mail address: hsj.judy@163.com (S. Hu).

¹ These authors contributed equally to this study.

PALABRAS CLAVE

Orexina-A;
OX1R;
Prepo-orexina;
Cáncer gástrico

La orexina-A se asocia con la inflamación mediante su con los receptores OX1R/OX2R y activar la prepo-orexina en tejidos neoplásicos de pacientes con cáncer gástrico

Resumen

Objetivo: El cáncer gástrico (CG) se ha convertido en la segunda causa principal de muerte asociada al cáncer. El objetivo de este estudio fue investigar la concentración de orexina-A y de los receptores asociados en tejidos tumorales de pacientes con CG.

Pacientes y métodos: Se seleccionó a 46 pacientes consecutivos con CG ($n = 46$) y a 13 pacientes con gastritis atrófica crónica (GAC) ($n = 13$). Al mismo tiempo, se utilizó como control a 18 individuos sanos que visitaron la unidad de reconocimiento médico (grupo N, $n = 18$). Se empleó un ELISA para analizar la concentración de orexina-A. Se usó un ensayo inmunohistoquímico para el análisis de OX1R y OX2R. Se aplicó tinción hematoxilina-eosina para evaluar la inflamación. Se utilizó PCR cuantitativa en tiempo real para detectar el ARNm de OX1R, OX2R y prepo-orexina. Se evaluó la infección por *Helicobacter pylori* (*H. pylori*) en suero.

Resultado: La expresión de orexina-A en pacientes con CG era considerablemente mayor en comparación con el grupo N y el grupo de GAC ($p < 0,05$). La expresión de orexina-A fue mayor en el grupo de GAC en comparación con el grupo N ($p < 0,05$). Los tejidos con cáncer gástrico presentaron una inflamación significativamente visible en comparación con el grupo N y el grupo de GAC ($p < 0,05$). La expresión de OX1R y OX2R fue notablemente menor en el grupo de CG en comparación con el grupo N y el grupo de GAC ($p < 0,05$). OX1R y OX2R fueron significativamente menores en el grupo de CG en comparación con el grupo de GAC ($p < 0,05$). La prepo-orexina se encontraba especialmente disminuida en tejidos tumorales del grupo de CG en comparación con el grupo N y el grupo de GAC ($p < 0,05$). La expresión de la orexina-A no se asoció al sexo, la edad o los grados diferenciales ($p > 0,05$). Los pacientes con GAC y CG registraron tasas de infección por *H. pylori* más elevadas.

Conclusión: La orexina-A se asoció con la inflamación al interactuar con los receptores OX1R/OX2R y activar la prepo-orexina en tejidos neoplásicos de pacientes con cáncer gástrico.

© 2019 Publicado por Elsevier España, S.L.U.

Introduction

Gastric cancer has become the second leading reason for the cancer-associated death and the fourth most common malignancy in the whole world,^{1,2} especially in the Eastern Europe, East Asia, South and central American.³ In the recent years, although the diagnostic and therapeutic approaches have been improved, the five years survival rates are also less than 30%.⁴ Meanwhile, more than 50% gastric cancer patients suffer from the tumor metastasis and tumor recurrence post the tumor resection.⁵ In clinical, for the late-date gastric cancer (or advanced gastric cancer), more than 40% of patients are resistant to the chemotherapy, which causes the poor survival.⁶ Therefore, discovering a novel prognostic biomarker to improve the diagnosis, facilitate the metastasis and predict the prognosis is critical and urgent.

Orexin A is the evolutionarily-conserved neuro-peptide that is firstly discovered by the subtractive cDNA cloning and the orphan receptor technology.⁷ Orexin A derives from a proteolytic cleavage of a common 130 amino acid precursor peptide, which named prepro-Orexin.⁸ Actually, the Orexin A mainly acts through two G-protein-coupled receptors, including orexin receptor 1 and 2 (OX1R and OX2R).⁹ The previous study reported that orexin A reduced the cell proliferation of pancreatic tumor cells and stimulated the growth in adrenal gland tumor cells.^{10,11} Thus, the Orexin A

is involved in this study to confirm the relationship between Orexin A and the gastric cancer.

Therefore, the present study investigated the levels of Orexin A and its associated receptors, OX1R and OX2R, in the tumor tissues of gastric cancer patients. Meanwhile, the correlations between the Orexin A levels and gender/age/differential grade were also evaluated by using the serum of gastric cancer patients.

Materials and methods**Subjects**

Total of 46 consecutive gastric cancer patients (GC group, $n = 46$) and 13 chronic atrophic gastritis patients (CAG group, $n = 13$) received from January 2016 to December 2016 in our hospital were recruited in this study. Meanwhile, 18 health individuals who visit the Medical Examination Department were involved in this study as the Normal control group (N group, $n = 18$). The Normal control group didn't include the patients with normal gastric histology or patient without atrophic chronic gastritis. The characteristics of the subjects were listed in [Table 1](#).

The usage of the tumor specimens was approved by the Ethics Committee of People's Hospital of Ningxia Hui

Table 1 Characteristics for the CAG patients, GC patients and normal individuals.

Characteristics	N group (n = 18)	CAG group (n = 13)	GC group (n = 46)	χ^2	p
<i>Gender</i>				2.673	>0.05
Male	13 (72.2%)	9 (69.2%)	35 (76.1%)		
Female	5 (27.8%)	4 (30.8%)	11 (23.9%)		
<i>Age</i>	55.00 ± 7.16	58.06 ± 7.41	60.43 ± 9.32	1.804	>0.05

Autonomous Region, Yinchuan, China. The written informed consents were obtained from all of the patients.

ELISA

The serum samples applied in this study were aliquots (0.5 ml) from the original samples (2 ml), where the blood from the fasting patients, and were collected into the serum-separator tubes. Then, the blood was centrifuged at 3000 r/min for 20 min at 4°C. The levels of Orexin A was examined using the Human Orexin (HCRT) ELISA Kit (Cat No. CSB-EL010230HU, CusaBio. Tech., Houston, TA, USA) according to the instruction of manufacturer. The absorbance was detected using the microplate reader (Mode: Multiskan Spectrum, Thermo Electron Corp., Waltham, MA, USA) at 450 nm.

Immunohistochemistry assay

The tumor tissues or the normal tissues were fixed with 4% paraformaldehyde (Sangon Biotech, Shanghai, China) for 30 min at room temperature and washed by using PBS for 3 times (5 min per time). Then, the tissues were sliced into sections and endogenous peroxidase was inactivated with 3% hydrogen peroxide (Sangon Biotech, Shanghai, China) for 10 min. The section were blocked with 10% goat serum (Hyclone, Logan, UT, USA) for 20 min, and washed with PBS for 3 times. The sections were treated with rabbit anti-human OX2R polyclonal antibody (1:2000, Cat. No. ab224368, Abcam Biotech., Cambridge, Massachusetts, USA) and rabbit anti-human OX2R polyclonal antibody (Cat. No. sc-402343, Santa Cruz Biothch., Santa Cruz, CA, USA) at 4°C overnight. Then, sections were incubated with horse radish peroxidase (HRP)-conjugated goat anti-rabbit IgG (1:1000, Cat. No. ab6721, Abcam Biotech., Cambridge, Massachusetts, USA) for 1 h at 37°C. Eventually, the sections were immersed in DAB solution (ZSGB Bio. Inc. Co., Beijing, China), and rinsed in distilled water. Images of sections were captured and observed with an inverted microscope (Model: CK40; Olympus, Japan) and analyzed by using an image-scanning system (Model: BH-2, Olympus, Japan).

Hematoxylin–eosin (HE) staining

The tumor tissues were treated as the above methods. The tumor tissues were cut into section with thickness of 4 μm and stained using hematoxylin (Nanjing Jiancheng Bioengineering Inst., Nanjing, China) and eosin (Biyotime Biotech. Shanghai, China), respectively. Finally, the sections were observed with an inverted microscope (Model: CK40; Olym-

Table 2 Primers for the RT-PCR assay.

Gene	Sequences	Length (bp)
<i>OX1R</i>		
Forwards	GCCACCCACTATTGTTCAAGAG	176
Reverse	TGCCAGCGTTCATCACAG	
<i>OX2R</i>		
Forwards	CTCGTGACCATCACCTGCC	109
Reverse	CCGACACGGTCTGTAGATAAGG	
<i>Prepro-Orexin</i>		
Forwards	CTTCCTCCACAAAGGTCTCC	131
Reverse	GAGCAAGTCTTTGACGACAGC	
<i>Actin</i>		
Forwards	TGACGTGGACATCCGCAAG	205
Reverse	CTGGAAGGTGGACAGCGAGG	

pus, Japan). The images were evaluated and analyzed with a professional image analysis software.

Quantitative real-time PCR (qRT-PCR)

Total RNAs in tumor or normal tissues were extracted by using the Trizol reagents (Beyotime Biotech., Shanghai, China) due to previous study reported.¹² The complementary DNAs (cDNAs) were synthesized with the Reverse Transcription (RT) Regent (Beyotime Biotech., Shanghai, China). mRNAs of OX1R, OX2R and prepro-Orexin were amplified using the Sybr Green I real-time PCR reagents (Western Biotech., Chongqing, China). The primers were synthesized by Western Biotech. (Chongqing, China) (Table 2). qRT-PCR conditions were listed as the followings: pre-denaturation for 4 min at 94°C, supplementing with 35 cycles of 94°C for 20 s, 60°C for 30 s, 72°C for 30 s. Finally, the PCR reaction was terminated at 72°C for 10 min. The relative mRNAs were analyzed by using a gel scanning system (version: GDS8000, UVP, Sacramento, CA, USA). The relative expression of PCR products were calculated by using the previous $2^{-\Delta\Delta ct}$ method.¹³

Measurement for serum *Helicobacter pylori* (*H. pylori*) infection

In this study, we measured the serum *H. pylori* infection by examining serum *H. pylori* IgG antibody titer using the commercial *Helicobacter pylori* IgG Detection ELISA Kit (Biohit, Helsinki, Finland) due to protocol of manufacturer. The

serum *H. pylori* was divided into *H. pylori* positive (*H. pylori*+) and *H. pylori* negative (*H. pylori*-).

Statistical analysis

The Data were represented as mean \pm standard deviation (SD) and analyzed with a SPSS software 20.0 (SPSS Inc., Chicago, Ull, USA). Tukey's *post hoc* test validated analysis of variance (ANOVA) was used to compare differences among multiple groups. All tests or experiments at least conducted for 6 repeats. The *p* values less than 0.05 was assigned as significant difference.

Results

Orexin A level was up-regulated in gastric cancer patients

The level of Orexin A in the serum of gastric cancer patients (GC), chronic atrophic gastritis patients (CAG) and normal subjects (N) was examined using ELISA assay. The results indicated that the Orexin A level in GC patients was significantly up-regulated compared to that in N group and CAG group (Fig. 1, $p < 0.05$). Meanwhile, the Orexin A level was also increased in CAG group compared to that in N group (Fig. 1, $p < 0.05$).

Gastric cancer tissues exhibited obvious inflammation

To compare the inflammation among all of three groups, the HE staining (Fig. 2A) was used in this study. The HE staining results showed that the gastric cancer tissues exhibited the significantly obvious inflammation compared to that of the N group and CAG group (Fig. 2B, $p < 0.05$). Meanwhile,

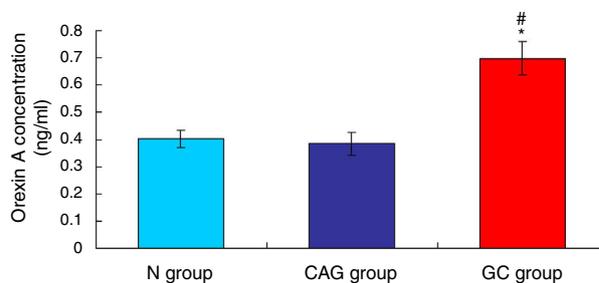

Figure 1 Evaluation for the serum Orexin A levels of the gastric cancer patients. * $p < 0.05$ vs. N group, # $p < 0.05$ vs. CAG group.

the CAG tissues inhibited significantly obvious inflammation compared to that of the N group (Fig. 2B, $p < 0.05$).

OX1R and OX2R expressions were down-regulated in gastric cancer patients

In this study, the Orexin A associated receptors, OX1R and OX2R, were examined by using the immunohistochemistry assay. The results showed that the OX1R expression was significantly down-regulated in GC group compared to that in N group and CAG group (Fig. 3A, $p < 0.05$). Meanwhile, OX1R expression in CAG group was also significantly lower compared to that in N group (Fig. 3A, $p < 0.05$). Moreover, OX2R expression was also significantly down-regulated in GC group and CAG group compared to that in N group (Fig. 3B, $p < 0.05$). Meanwhile, OX2R expression was lower significantly in GC group compared to that in CAG group (Fig. 3B, $p < 0.05$).

Furthermore, the RT-PCR assay also showed that the OX1R (Fig. 4A) and OX2R (Fig. 4B) mRNA expressions in GC group were lower significantly compared to that in N group and

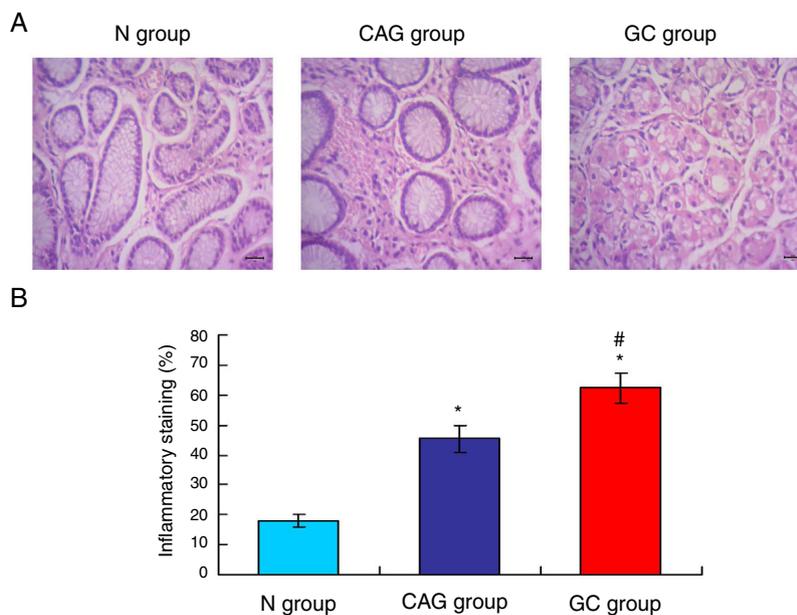

Figure 2 HE staining for inflammation in the tumor tissues of gastric cancer patients. (A) HE staining images for the inflammation. (B) Statistical analysis for the HE staining results. * $p < 0.05$ vs. N group, # $p < 0.05$ vs. CAG group. Magnification, 400 \times .

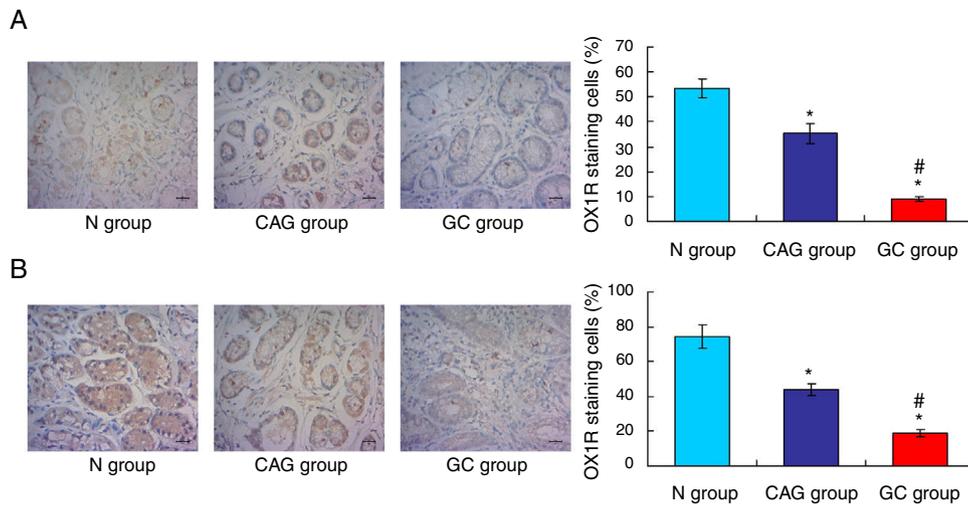

Figure 3 Immunohistochemistry assay for evaluating OX1R and OX2R expression in the tumor tissues of gastric cancer patients. (A) Evaluation for OX1R expression in tumor tissues. (B) Evaluation for OX2R expression in tumor tissues. * $p < 0.05$ vs. N group, # $p < 0.05$ vs. CAG group. Magnification, 400 \times .

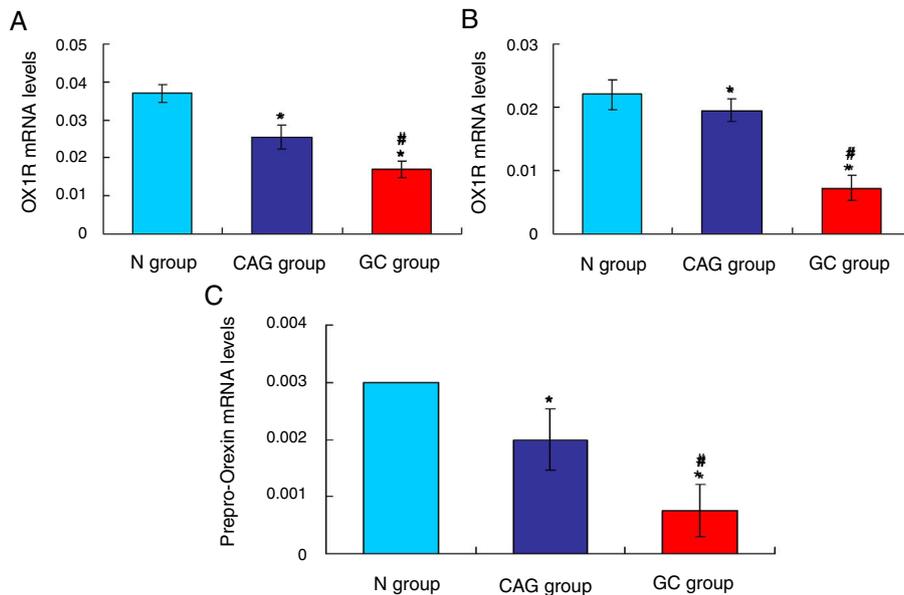

Figure 4 qRT-PCR assay for evaluating OX1R, OX2R and prepro-Orexin mRNA expression in the tumor tissues of gastric cancer patients. (A) Evaluation for OX1R mRNA expression in tumor tissues. (B) Evaluation for OX2R mRNA expression in tumor tissues. (C) Evaluation for prepro-Orexin mRNA expression in tumor tissues. * $p < 0.05$ vs. N group, # $p < 0.05$ vs. CAG group.

CAG group ($p < 0.05$). Also, OX1R (Fig. 4A) and OX2R (Fig. 4B) mRNA was also significantly decreased in CAG group compared to that in N group ($p < 0.05$).

Prepro-Orexin depleted in tumor tissues of gastric cancer patients

The Orexin A mainly produced or transformed by the prepro-Orexin in the cells, but not by the other channels.¹⁴ Therefore, in order to verify the cause that induced the increased levels of Orexin A in tumor tissues of gastric cancer patients, the prepro-Orexin expression was evaluated using RT-PCR assay. The results indicated that prepro-Orexin was

significantly depleted in tumor tissues of GC group compared to that in tissues of N group and CAG group (Fig. 4C, $p < 0.05$). Also, the prepro-Orexin mRNA expression was lower significantly in CAG group compared to that in N group (Fig. 4C, $p < 0.05$).

Orexin A expression was un-associated with gender, age and differential grades

Our results showed that there were no significant differences for the Orexin A levels between male gastric cancer patients and female patients (Fig. 5A, $p > 0.05$). There were also no significant differences for the Orexin A levels between gas-

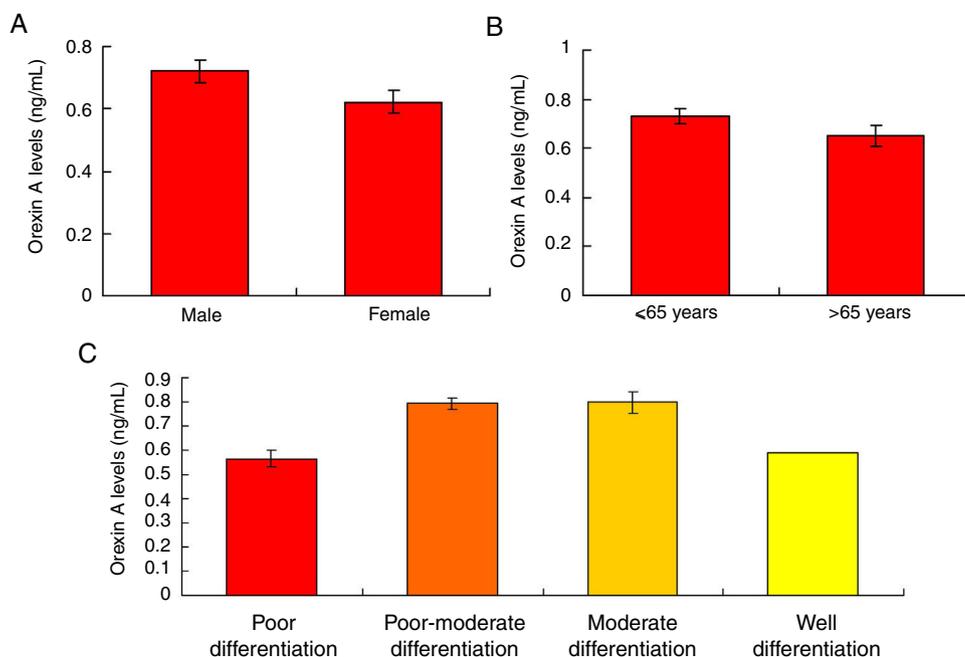

Figure 5 Determination for the associations of Orexin A between male and female (A), ≤65 years and >65 years (B), or among differential grades (C).

Table 3 Measurements for the serum *H. pylori* in different groups.

<i>H. pylori</i>	N group (n = 18)	CAG group (n = 13)		GC group (n = 46)
		CAG-IM	CAG-NIM	
<i>H. pylori</i> -	13 (72.22%)	5 (83.33%)	6 (46.15%)	19 (41.30%)
<i>H. pylori</i> +	5 (27.78%)	7 (100.00%) [#]	1 (16.67%)	27 (58.70%)*

CAG-IM: chronic atrophic gastritis with intestinal metaplasia; CAG-NIM: chronic atrophic gastritis without intestinal metaplasia.

* $p < 0.05$ vs. N group.

$p < 0.05$ vs. CAG-NIM group.

tric patients less than 65 years and more than 65 years (Fig. 5B, $p > 0.05$). Moreover, the Orexin A levels were also un-associated with the differential grades (poor, poor-moderate, moderate and well differentiation) of the gastric cancer (Fig. 5C, $p > 0.05$).

The CAG and GC patients demonstrated higher *H. pylori* infection rates

According to the ELISA results for *Helicobacter pylori* infection, *H. pylori*+ rates in both CAG group and GC group were higher significantly compared to that in the N group (Table 3, $p < 0.05$). However, there was no significant difference for *H. pylori*+ rate between CAG group and GC group (Table 3, $p > 0.05$). Moreover, majority of CAG patients with the atrophic gastritis and intestinal metaplasia in adjacent mucosa (CAG-IM group) demonstrated higher intestinal metaplasia rates (83.33% vs. 16.67% in *H. pylori*- group and 100% vs. 0.00% in *H. pylori*+ group), comparing to the

CAG patients without intestinal metaplasia (CAG-NIM group) (Table 3, $p < 0.05$).

H. pylori infection was not associated with OLGIM grading of CAG patients

The chronic atrophic gastritis patients were divided into grade 0, I, II, III, IV, according to OLGIM staging protocol. The results indicated that there were no significant differences between *H. pylori* infection and the OLGIM grading of CAG patients (Table 4, $p > 0.05$).

Discussion

To our best knowledge, the present study is the first investigation for evaluating Orexin A and its receptors in tumor tissues of gastric cancer patients.^{8,15} In order to verify the roles of Orexin A in the tumor tissues of gastric cancer patients and associated mechanisms, the levels of Orexin A and OX1R/OX2R were evaluated in this study.

Table 4 Relationship between *H. pylori* infection and OLGIM classification.

	0	I	II	III	IV	<i>p</i>
<i>H. pylori</i> – (<i>n</i> = 6)	0 (0.00%)	1 (16.67%)	2 (33.33%)	3 (50.00%)	0 (0.00%)	>0.05
<i>H. pylori</i> + (<i>n</i> = 7)	0 (0.00%)	1 (14.29%)	2 (28.57%)	4 (57.14%)	0 (14.29%)	

The previous studies^{11,16} reported that there Orexin A plays both of proliferative roles and apoptotic roles, according to the different type of tumor cells. The Orexin A triggers the tumor cells proliferation in adrenal gland tumors and inhibited cell growth in the colon cancer.^{11,16} In our study, the serum Orexin A expression was significantly increased in the tumor tissues of gastric cancer patients compared to that in normal health individuals and CAG patients. This result suggests that the Orexin A was associated with the tumor cell proliferation in tumor tissues, which is consistent with the previous study *in vitro*.¹⁵

The OX1R and OX2R have been discovered to be expressed in plenty of tumor cell lines, and which have been proven to be negatively correlated with Orexin A expression.^{17,18} Therefore, in order to explore the potential mechanism for the Orexin A associated gastric cancer cells proliferation, the OX1R and OX2R expressions were evaluated in this study. Both of the immunohistochemistry assay and RT-PCR assay results showed that the OX1R and OX2R expressions in tumor tissues of gastric cancer patients were lower significantly compared to that in normal individuals and in tissues of CAG patients. These results suggest that the receptors mediated the tumor growth and were depleted by the increased expression of Orexin A in the tumor tissues of GC patients.

According to the previous study,¹⁹ the gender, age and differential grades affect the tumor progression in clinical, therefore, we evaluated the effects of gender, age and differential grades on the serum Orexin levels. Our results illustrated that there were no significant differences for the Orexin A expression between male and female, age less and more than 65 years and among different differential grades, which is consistent with the previous study.²⁰ Therefore, supplementing with the concise clinical trials, the Orexin A might become a promising biomarker for predicting the progression of gastric cancer in clinical.

Moreover, the previous studies^{21,22} reported that the inflammation, cell proliferation and pro-apoptotic effects are associated with the *H. pylori* infection. We speculated that the Orexin-associated inflammation might be correlated with the *H. pylori* infection. Therefore, in this study, we evaluated the *H. pylori* infection in all normal, CAG and GC patients. The findings showed that CAG and GC patients demonstrated higher *H. pylori* infection rates. Also, majority of CAG patients illustrated intestinal metaplasia (83.33% in *H. pylori*– group and 100% in *H. pylori*+ group). These results suggest that the occurrence of CAG and GC is associated with the *H. pylori* infection, which are consistent with the previous study.²³ Moreover, the chronic atrophic gastritis were divided into grade 0, I, II, III, IV, due to the OLGIM staging protocol. However, we found that there were no significant differences between *H. pylori* infection (*H. pylori*– or *H. pylori*+) and the OLGIM grading of CAG.

Conclusions

The present study demonstrated that Orexin A was associated with inflammation by interacting with OX1R/OX2R receptor and activating prepro-Orexin in tumor tissues of gastric cancer patients. In summary, the findings in this provided a novel insight to the biological activity of Orexin A on the gastric cancer, which might bring important implication for the health of patients.

Conflict of interest

Authors declare no competing financial or commercial interests in this manuscript.

Acknowledgements

This work was funded by Ningxia Nature Science Foundation (Grant No. 2019AAC03159), National Natural Science Foundation of China (Grant No. 81460207) and Science and Technology Key R&D Projects in Ningxia (Grant No. 2016KJHM85), and Scientific Research Project of Higher Schools in Ningxia (Grant No. NGY2018-83, NGY2018-73).

References

- Torre LA, Bray F, Siegel RL, Ferlay J, Lortet-Tieulent J, Jemal A. Global cancer statistics, 2012. *CA Cancer J Clin*. 2015;65:87–108. <http://dx.doi.org/10.3322/caac.21262>.
- Gonzalez-Cordero PL, Vara-Brens D, Pecero-Hormigo MDC, Mates-Rondriguez JM, Molina-Infante J, Martinez Mateo YA, et al. Plexiform fibromyxoma, a rare mesenchymal gastric tumor. *Gastroenterol Hepatol*. 2018;41:166–7. <http://dx.doi.org/10.1016/j.gastrohep.2017.11.001>.
- Zhou J, Ma X, Bi F, Liu M. Clinical significance of circulating tumor cells in gastric cancer patients. *Oncotarget*. 2017;8:25713–20. <http://dx.doi.org/10.18632/oncotarget.14879>.
- Correia M, Machado JC, Ristimaki A. Basic aspects of gastric cancer. *Helicobacter*. 2009;14 Suppl 1:36–40. <http://dx.doi.org/10.1111/j.1523-5378.2009.00696.x>.
- Marrelli D, De Stefano A, de Manzoni G, Morgagni P, Di Leo A, Roviello F. Prediction of recurrence after radical surgery for gastric cancer: a scoring system obtained from a prospective multicenter study. *Ann Surg*. 2005;241:247–55.
- Hartgrink HH, Jansen EP, van Grieken NC, van de Velde CJ. Gastric cancer. *Lancet*. 2009;374:477–90. [http://dx.doi.org/10.1016/S0140-6736\(09\)60617-6](http://dx.doi.org/10.1016/S0140-6736(09)60617-6).
- Sakurai T, Amemiya A, Ishii M, Matsuzaki I, Chemeli RM. Orexins and orexin receptors: a family of hypothalamic neuropeptides and G protein-coupled receptors that regulate feeding behavior. *Cell*. 1998;92:573–85.
- Wen J, Zhao Y, Shen Y, Guo L. Effect of orexin A on apoptosis in BGC-823 gastric cancer cells via OX1R through

- the AKT signaling pathway. *Mol Med Rep.* 2015;11:3439–44, <http://dx.doi.org/10.3892/mmr.2015.3190>.
9. Kukkonen JP. Physiology of the orexinergic/hypocretinerigic system: a revisit in 2012. *Am J Physiol Cell Physiol.* 2002;283:C1567–91, <http://dx.doi.org/10.1152/ajpcell.00227.2012>.
 10. Rouet-Benzineb P, Rouyer-Fessard C, Jarry A, Avondo V, Pouzet C, Yanagisawa M, et al. Orexins acting at native OX1 receptor in colon cancer and neuroblastoma cells or at recombinant OX1 receptor suppress cell growth by inducing apoptosis. *J Biol Chem.* 2004;279:45875–86.
 11. Voisin T, Firar AE, Avondo V, Laburthe M. Orexin-induced apoptosis: the key role of the seven-transmembrane domain orexin type 2 receptor. *Endocrinology.* 2006;147:4977–84.
 12. Lopez Marcano AJ, Ramia Angel JM, de la Plaza Liamas R, Al-Swely F, Manuel Vaquez A, Garcia Amador C, et al. Triple pancreatic lesion in a patient with von hippel-lindau disease. *Gastroenterol Hepatol.* 2018;41:446–8, <http://dx.doi.org/10.1016/j.gastrohep.2017.07.010>.
 13. Livak KJ, Schmittgen TD. Analysis of relative gene expression data using real-time quantitative PCR and the 2- $\Delta\Delta Ct$ method. *Methods.* 2001;25:402–8.
 14. Tang S, Huang W, Lu S, Lu L, Li G, Chen X, et al. Increased plasma orexin-A levels in patients with insomnia disorder are not associated with prepro-orexin or orexin receptor gene polymorphisms. *Peptides.* 2017;88:55–61, <http://dx.doi.org/10.1016/j.peptides.2016.12.008>.
 15. Liu Y, Zhao Y, Ju S, Guo L. Orexin A upregulates the protein expression of OX1R and enhances the proliferation of SGC-7901 gastric cancer cells through the ERK signaling pathway. *Int J Mol Med.* 2015;35:539–45, <http://dx.doi.org/10.3892/ijmm.2014.2038>.
 16. Spinazzi R, Rucinski M, Neri G, Malendowicz LK, Nussdorfer CG. Prepro-orexin and orexin receptors are expressed in cortisol-secreting adrenocortical adenomas, and orexins stimulate in vitro cortisol secretion and growth of tumor cells. *J Clin Endocrinol Metab.* 2005;90:3544–9.
 17. Bieganska K, Sokolowska P, Jöhren O, Zawilska JB. Orexin A suppresses the growth of rat C6 glioma cells via a caspase-dependent mechanism. *J Mol Neurosci.* 2012;48:706–12.
 18. Ju SJ, Zhao Y, Chang X, Guo L. Orexin A protects cells from apoptosis by regulating FOX1 and mTORC1 through the OX1R/PI3K/AKT signaling pathway in hepatocytes. *Int J Mol Med.* 2014;34:153–9, <http://dx.doi.org/10.3892/ijmm.2014.1769>.
 19. Hattori A, Tsunoda M, Konuma T, Kobayashi M, Nagy T, Glushka J, et al. Cancer progression by reprogrammed BCAA metabolism in myeloid leukaemia. *Nature.* 2017;545:500–4, <http://dx.doi.org/10.1038/nature22314>.
 20. Meistere I, Werner S, Zayakin P, Silina K, Rulle U, Pismennaja A, et al. The prevalence cancer-associated autoantibodies in patients with gastric cancer and progressive grades of premalignant lesions. *Cancer Epidemiol Biomarkers Prev.* 2017;26:1564–74, <http://dx.doi.org/10.1158/1055-9965.EPI-17-0238>.
 21. Zhang S, Huang J, Xie X, He Y, Mo F, Luo Z. Quercetin from *Polygonum capitatum* protects against gastric inflammation and apoptosis associated with *Helicobacter pylori* infection by affecting the levels of p38MAPK, Bcl-2 and Bax. *Molecules.* 2017;22:E744, <http://dx.doi.org/10.3390/molecules22050744>.
 22. Gonciarz W, Krupa A, Hinc K, Obuchowski M, Moran AP, Gajewski A, et al. The effect of *Helicobacter pylori* infection and different *H. pylori* components on the proliferation and apoptosis of gastric epithelial cells and fibroblasts. *PLoS ONE.* 2019;14:e0220636, <http://dx.doi.org/10.1371/journal.pone.0220636>.
 23. Watari J, Chen N, Amenta PS, Fukui H, Oshima T, Tomita T, et al. *Helicobacter pylori* associated chronic gastritis, clinical syndromes, precancerous lesions, and pathogenesis of gastric cancer development. *World J Gastroenterol.* 2014;20:5461–73.