

Revista Colombiana de REUMATOLOGÍA



www.elsevier.es/rcreuma

Case report

Interosseous atrophy beyond rheumatoid arthritis, a manifestation of amyotrophic lateral sclerosis



Santiago Bernal-Macías a,b,*, Karen Gualdrón-Chaparro a,b

- ^a Department of Internal Medicine, Hospital Universitario San Ignacio, Bogotá, Colombia
- ^b Faculty of Medicine, Pontificia Universidad Javeriana, Bogotá, Colombia

ARTICLE INFO

Article history: Received 9 October 2020 Accepted 4 December 2020 Available online 4 November 2022

Keywords: Amyotrophic lateral sclerosis Sign of the anatomical double snuffbox Split hand

Palabras clave: Esclerosis amiotrófica lateral Signo de doble tabaquera anatómica Signo de la mano partida

ABSTRACT

Interosseous atrophy of the hand is not an exclusive finding of rheumatoid arthritis, and in the case of amyotrophic lateral sclerosis it has a significant diagnostic and prognostic value. The physical examination and evidence of the "split hand" sign or sign of the double anatomical snuffbox is a finding that should alert the clinician to the need for complementary studies in order to rule out neurological pathology.

© 2021 Asociación Colombiana de Reumatología. Published by Elsevier España, S.L.U. All rights reserved.

Atrofia de interóseos más allá de la artritis reumatoide, una manifestación de esclerosis lateral amiotrófica

RESUMEN

La atrofia de interóseos de la mano no es un hallazgo exclusivo de la artritis reumatoide, en el caso de la esclerosis lateral amiotrófica tiene un valor diagnóstico y pronóstico significativo, por lo que la exploración física y la evidencia del signo de la mano partida o signo de la doble tabaquera anatómica es un hallazgo que debe alertar al clínico de la necesidad de realizar estudios complementarios para descartar una patología neurológica.

© 2021 Asociación Colombiana de Reumatología. Publicado por Elsevier España, S.L.U.

Todos los derechos reservados.

Introduction

Interosseous atrophy in the context of rheumatoid arthritis is a frequent finding, described for several years now, which is correlated with the loss of prehensile strength and functionality of the hand. This is due more to a compromise in

PII of original article: S0121-8123(21)00006-2

^{*} Corresponding author.

E-mail address: sbernal@husi.org.co (S. Bernal-Macías).

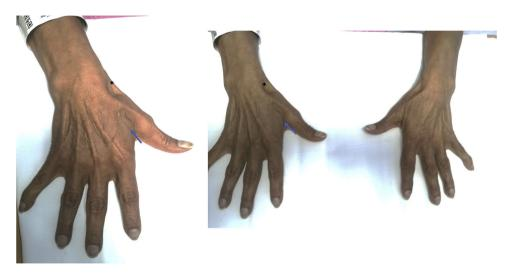

Figure 1 – A) Atrophy of the first dorsal interosseous, right hand (arrows). B) Compared hands. Greater atrophy of the first dorsal interosseous of the right hand is observed.

the relationship of the muscle-joint system rather than to a compromise of the neuromuscular or nerve junction; however, there are other entities that present interosseous atrophy and in some cases they have unusual locations, different that those that are usually seen in rheumatoid arthritis. 1–3

Clinical summary

A 66-year-old female patient, with a history of amyotrophic lateral sclerosis and bulbar involvement, in outpatient management with riluzole, who consults due to a clinical picture of 8 months of evolution consisting of dysphagia, initially for solids and later for liquids, associated with loss of approximately 22 kg in the mentioned period. Due to this clinical picture, the patient was in outpatient follow-up by internal medicine, which indicated a video swallowing study, in which severe dysphagia with involvement of the oral preparatory and pharyngeal phases of swallowing was found. During the study, aspiration occurred, for which the patient was referred to the emergency room for a gastrostomy. Within the family history, she stated that her mother died of respiratory failure in the context of amyotrophic lateral sclerosis of bulbar subtype.

At the physical examination on admission, the patient was hemodynamically stable, with no need for supplemental oxygen, cachectic, without cardiopulmonary or abdominal alterations; at the neurological level, she presented mutism, with fasciculations in the right hemitongue, decrease in both proximal and distal strength in the upper limbs (3/5), as well as loss of fine and gross motor skills in the hands that made it impossible for her to clamp or grasp objects. The foregoing was associated with hypotrophy of the interosseous and lumbrical muscles of both hands, asymmetric, more marked in the right hand, in which the sign of the double anatomical snuffbox or "split hand" was evident (Fig. 1); no involvement of the hypothenar region was found (there is no image of that).

Due to severe dysphagia, the patient required hospitalization in order to perform a gastrostomy, which was carried out without complications, with adequate tolerance to enteral nutrition boluses, and after 2 days of hospitalization, she was discharged without complications.

Discussion

Amyotrophic lateral sclerosis is a heterogeneous neurodegenerative disease that affects both upper and lower motor neurons, with a wide spectrum of clinical motor and nonmotor manifestations.⁴ Motor involvement of the extremities is usually one of the initial manifestations in up to 60% of patients, with asymmetric involvement of the upper or lower limbs. On the other hand, bulbar involvement, which manifests itself with progressive dysarthria, followed by dysphagia and emotional lability, is also another frequent initial manifestation of this entity.^{4,5}

In 1992, Wilbourn⁶ described the involvement of the hand, which was later named "split hand sign" or "double anatomic snuffbox sign" in patients with amyotrophic lateral sclerosis. Clinically, this finding corresponds to the atrophy of the first dorsal interosseous and the thenar region, but sparring the hypothenar region due to the compromise of the muscles innervated by the median nerve (abductor pollicis brevis and opponens muscle of the thumb) and the ulnar nerve (first dorsal interosseus, flexor pollicis brevis, adductor pollicis). The muscles of the hypothenar region (abductor digiti minimi) are not completely affected, which has its corresponding correlation with the evident compromise of these nerves by electrodiagnosis.

The finding described by Wilbourn⁶ was considered ominous in the context of the established amyotrophic lateral sclerosis; however, subsequent works highlight its importance for early diagnosis of the disease, being able to establish its phenotype and being part of the prognosis, according to other clinical and electrodiagnostic characteristics. ^{5–8} Although it cannot be catalogued as a pathognomonic sign of amyotrophic lateral sclerosis and there are other differential diagnoses, it has moderate sensitivity (52–74%) and good specificity

(80–95%) in relation to other neurodegenerative entities with motor nerve involvement. 5,6,9–11

It is of great importance to highlight that, even though it is not the case of our patient, the finding of the double anatomical snuffbox signis relevant in those patients with no history of this disease, since it can guide the clinician in the challenging diagnosis of amyotrophic lateral sclerosis. However, it should be emphasized, as established by Wilbourn, that not all atrophies of the first dorsal interosseous and thenar region result in amyotrophic lateral sclerosis; a correlation with electrodiagnosis is required to have a more accurate diagnosis.⁷

Conclusion

Physical examination and anamnesis continue to be fundamental tools in the clinical diagnosis of different entities, being essential in the area of rheumatology and in other areas of medicine. It must be remembered that the human body is the book in which diseases write their stories and it is up to us to read what they want to tell us.

Ethical Considerations

The central research committee of the Hospital Universitario San Ignacio and the Pontificia Universidad Javeriana approved the research. The authors have complied with the relevant ethical standards for publication and have the informed consent of the patients.

Conflict of interest

The authors declare that they have no conflict of interest.

REFERENCES

 Amick LD. Muscle atrophy in rheumatoid arthritis: An electrodiagnostic study. Arthritis Rheum. 1960;3:54–63, http://dx.doi.org/10.1002/art.1780030107.

- Rodrigues M, Rodrigues J, Afonso C, Santos-Faria D, Peixoto D, Teixeira F, et al. Hand function and adaptive equipment use in patients with rheumatoid arthritis. Acta Reumatol Port. 2019;44:273–80.
- Rajagopalan A, Burne JA. Stretch reflexes and joint dynamics in rheumatoid arthritis. Exp Brain Res. 2010;201:37–45, http://dx.doi.org/10.1007/s00221-009-2010-3.
- Hardiman O, Al-Chalabi A, Chio A, Corr EM, Logroscino G, Robberecht W, et al. Amyotrophic lateral sclerosis. Nat Rev Dis Prim. 2017;3:17071, http://dx.doi.org/10.1038/nrdp.2017.71.
- Eisen A, Kuwabara S. The split hand syndrome in amyotrophic lateral sclerosis. J Neurol Neurosurg Psychiatry. 2012;83:399–403, http://dx.doi.org/10.1136/jnnp-2011-301456.
- Wilbourn AJ. The "split hand syndrome". Muscle Nerve. 2000;23:138, http://dx.doi.org/10.1002/ (SICI)1097-4598(200001)23:1<138::AID-MUS22>3.0.CO;2-7.
- Kim JE, Hong YH, Lee JH, Ahn SW, Kim SM, Park KS, et al. Pattern difference of dissociated hand muscle atrophy in amyotrophic lateral sclerosis and variants. Muscle Nerve. 2015;51:333-7, http://dx.doi.org/10.1002/mus.24323.
- Kulkantrakorn K, Suksasunee D. Clinical, electrodiagnostic, and outcome correlation in ALS patients in Thailand. J Clin Neurosci. 2017;43:165–9, http://dx.doi.org/10.1016/j.jocn.2017.05.034.
- Torres-Navarro I. Amyotrophy of the first dorsal interosseous muscle or sign of the double anatomical snuffbox, a diagnostic clue in amyotrophic lateral sclerosis. Med Clin (Barc). 2019;153:131, http://dx.doi.org/10.1016/j.medcli.2018.10.014.
- Menon P, Kiernan MC, Yiannikas C, Stroud J, Vucic S. Split-hand index for the diagnosis of amyotrophic lateral sclerosis. Clin Neurophysiol. 2013;124:410–6, http://dx.doi.org/10.1016/j.clinph.2012.07.025.
- Kuwabara S, Sonoo M, Komori T, Shimizu T, Hirashima F, Inaba A, et al. Dissociated small hand muscle atrophy in amyotrophic lateral sclerosis: Frequency, extent, and specificity. Muscle Nerve. 2008;37:426–30, http://dx.doi.org/10.1002/mus.20949.